



1 Cellulitis



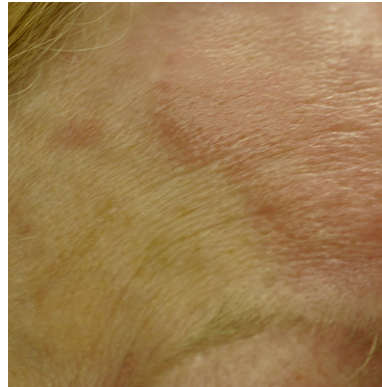

2 Facial cellulitis



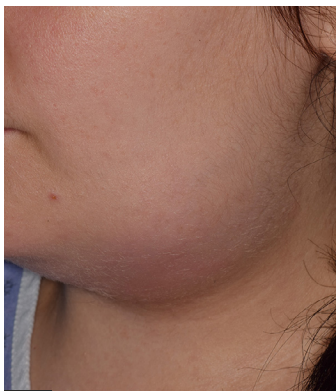

3 Neck cellulitis of dental origin



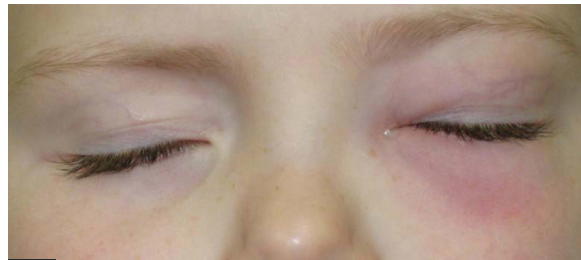

4 Mild periorbital cellulitis

! EXAMPLES OF WARNING SIGNS TO LOOK FOR



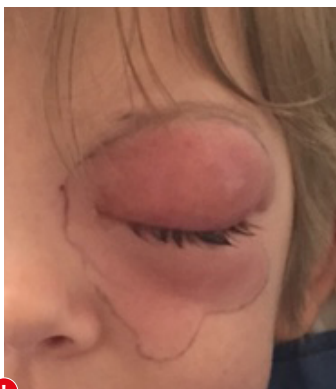

! 5 Orbital involvement



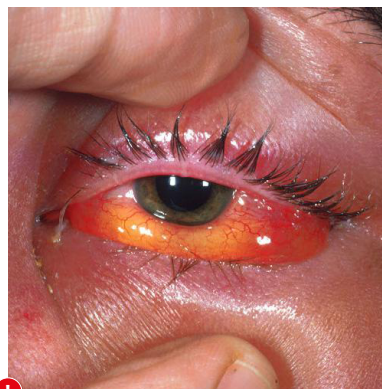

! 6 Chemosis

Source :

All the photos in this tool were reproduced with their authors' permission. For further details regarding the source of these photos, consult the [additional appendices](#) to the report in support of the optimal usage guide concerning cellulitis in adults and children.